# NPWT Application Case Scenarios

# Wounds smaller than Transfer Pad





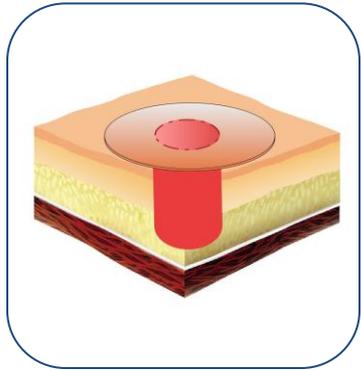

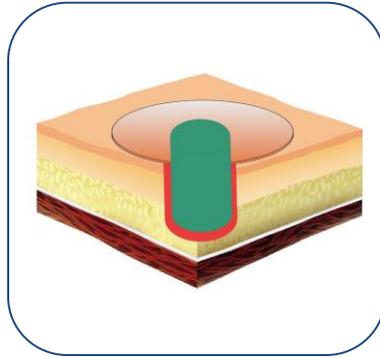

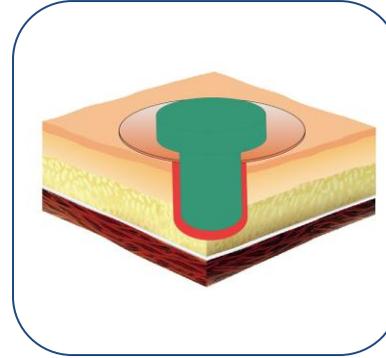

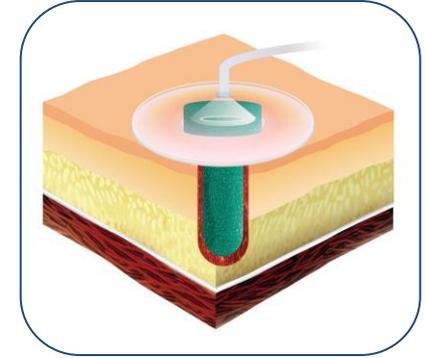

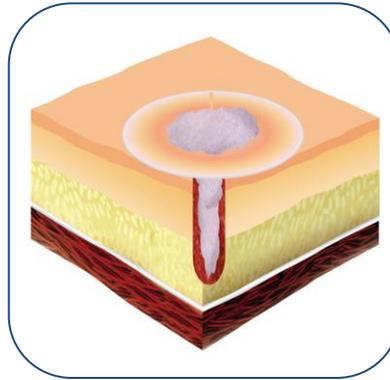

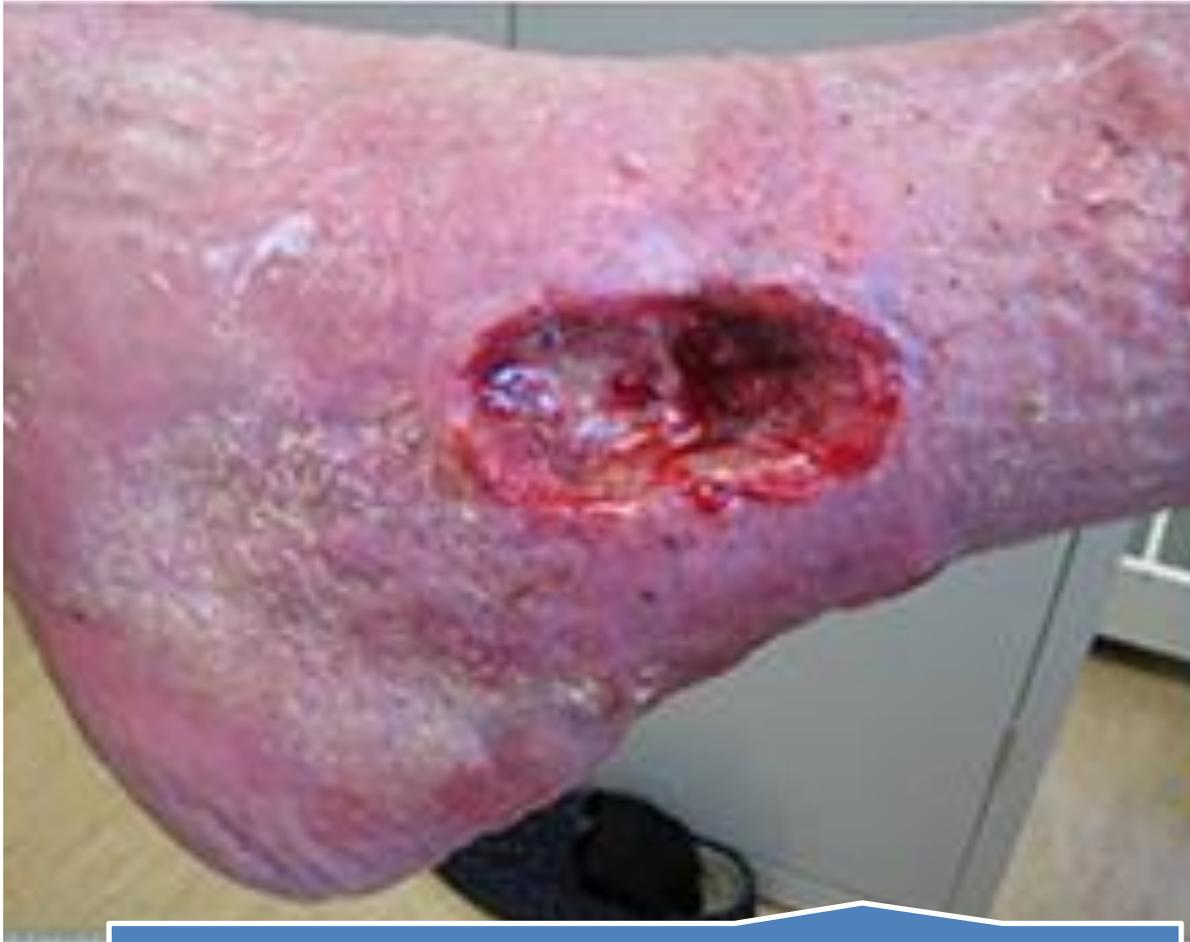

# Pressure Ulcer



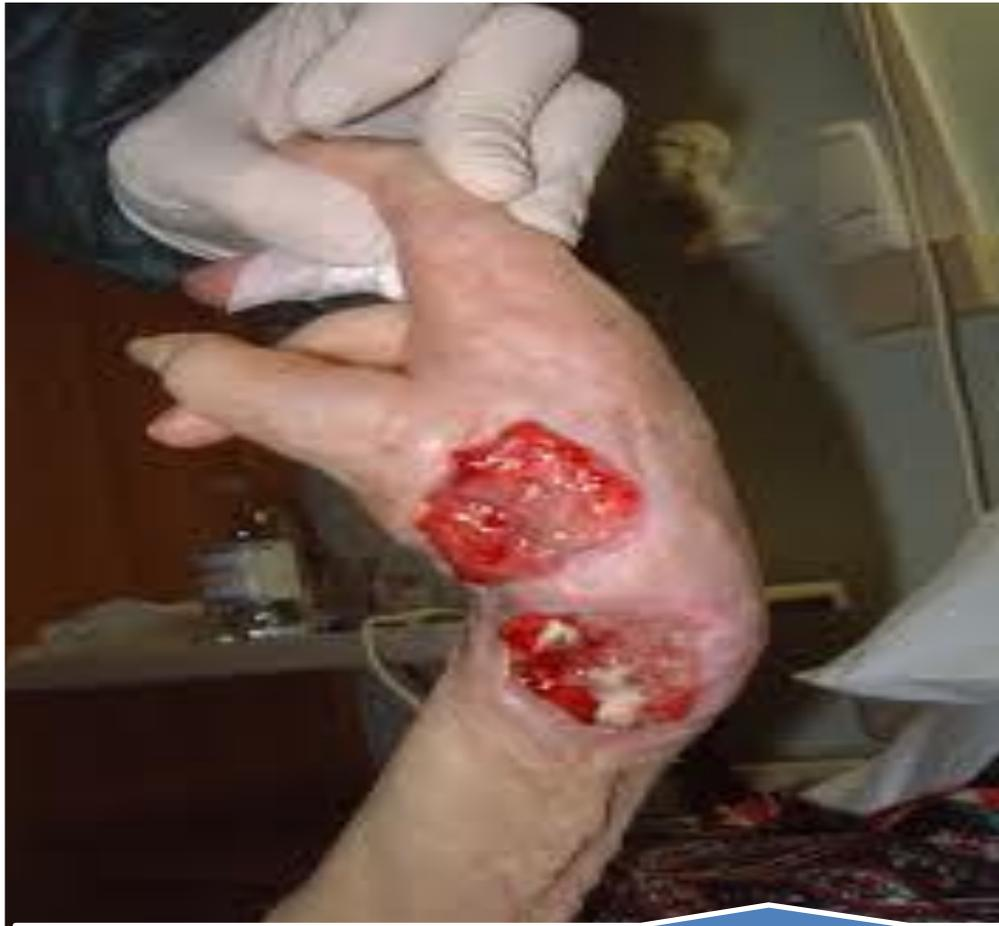

# Pressure Ulcer

# Mixed Venous Arterial Ulcers





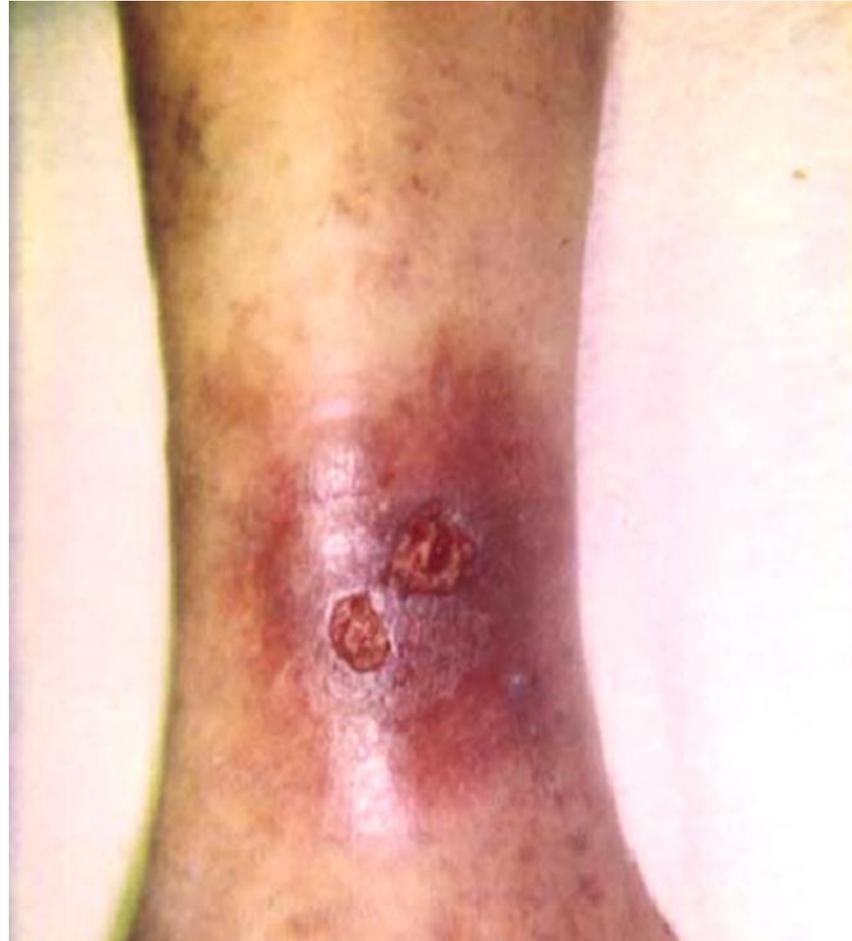

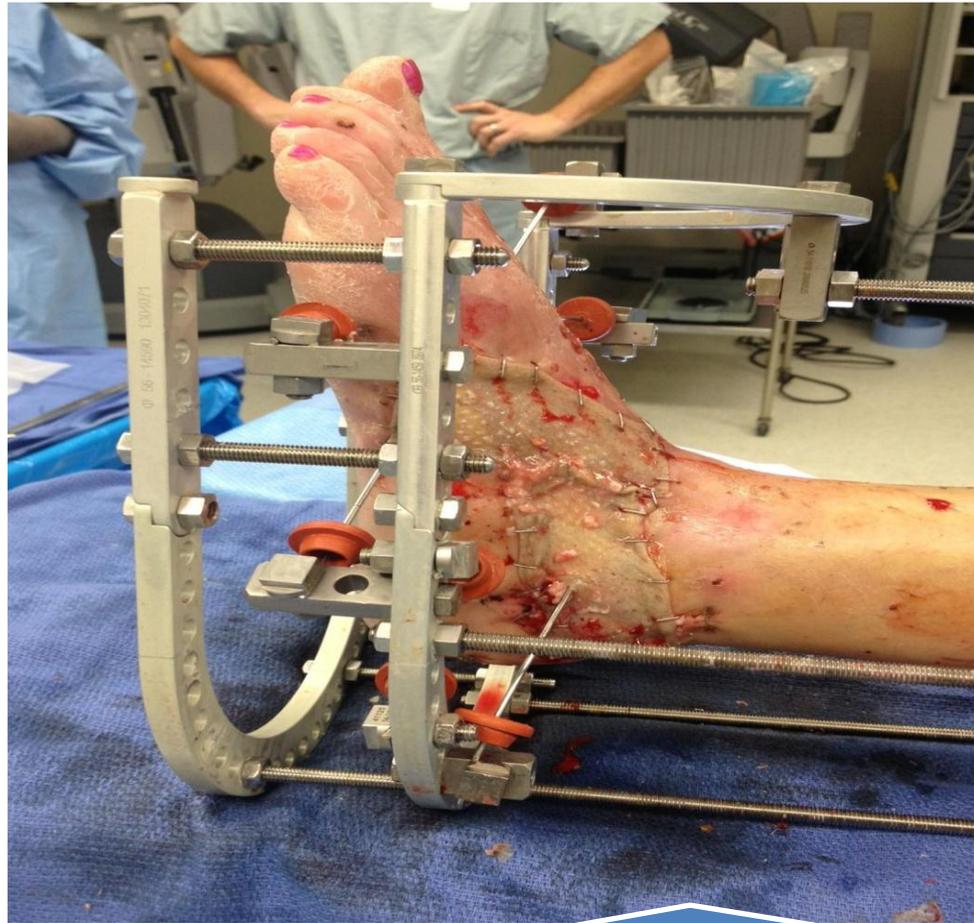

# Skin Graft

# Acute Wound



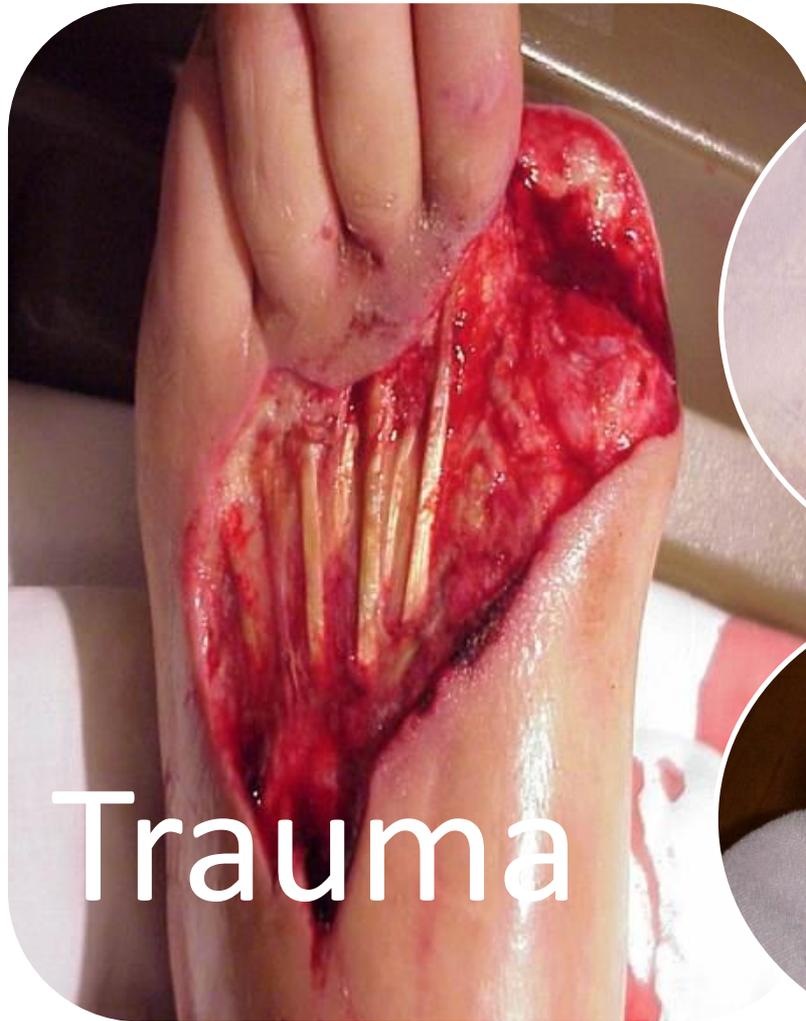

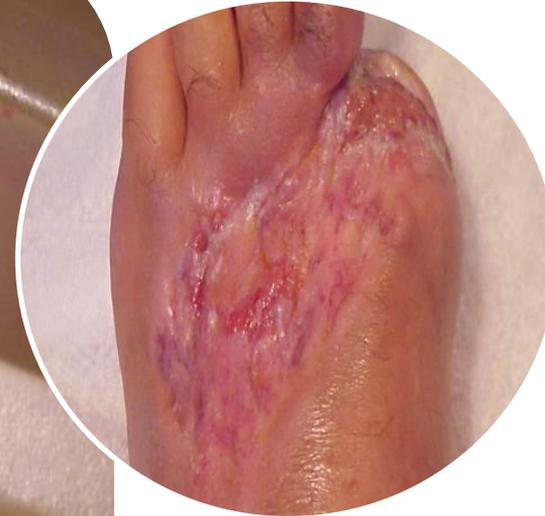

Graft



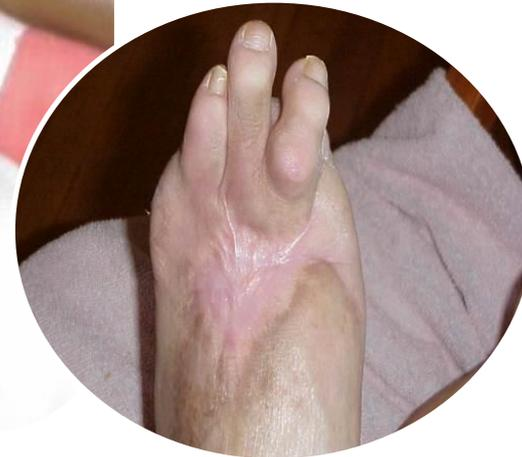

Healed



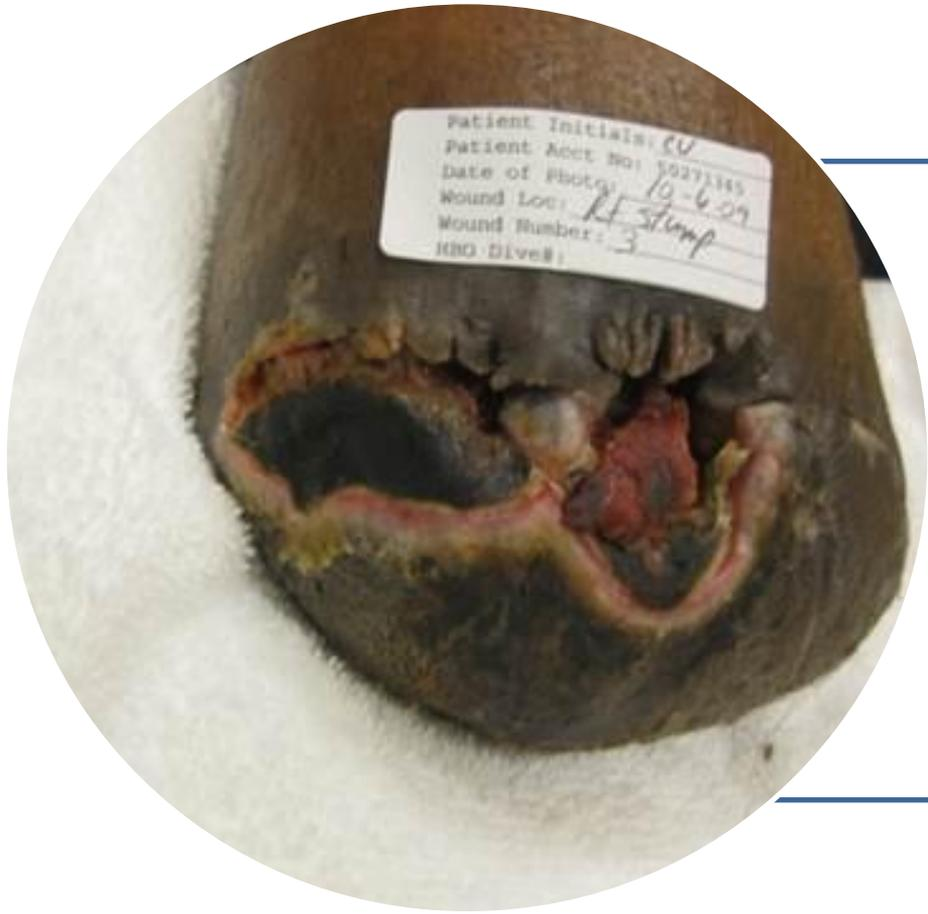

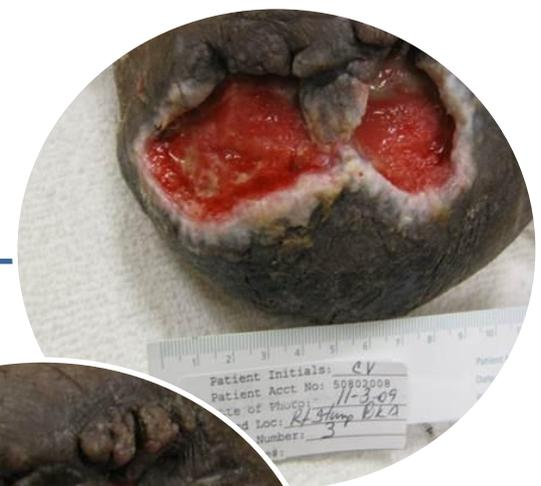

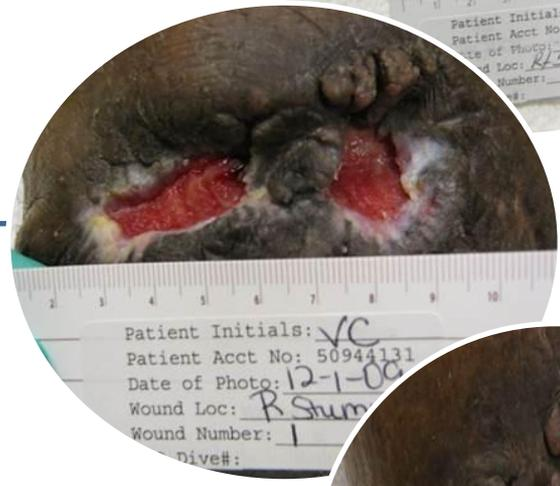

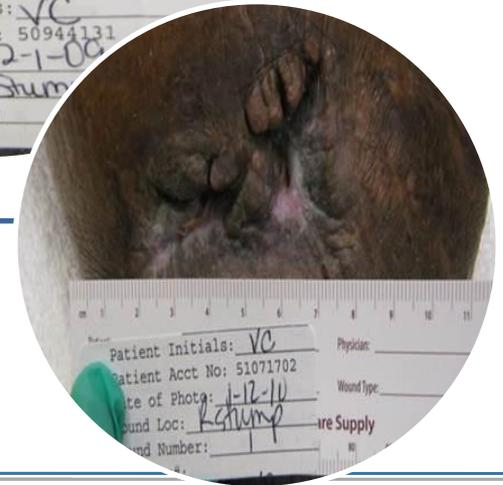

Unable to obtain a seal



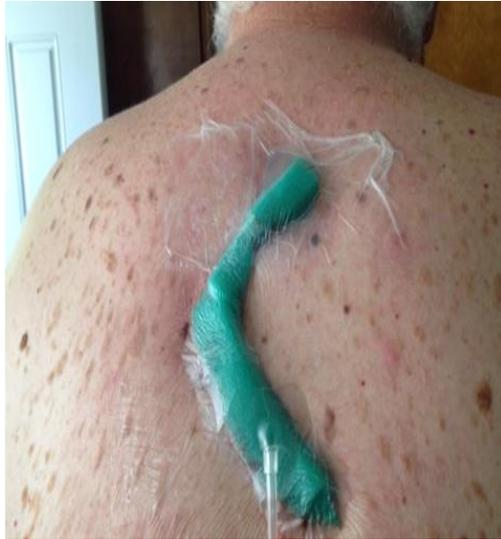

Undressed wounds



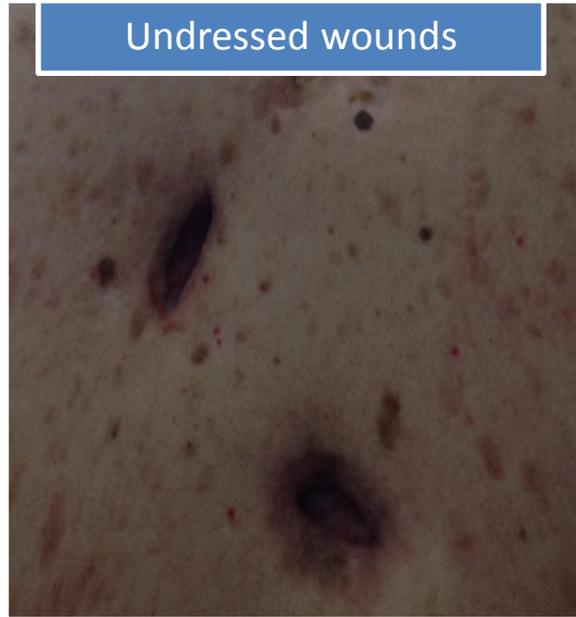

Modified technique





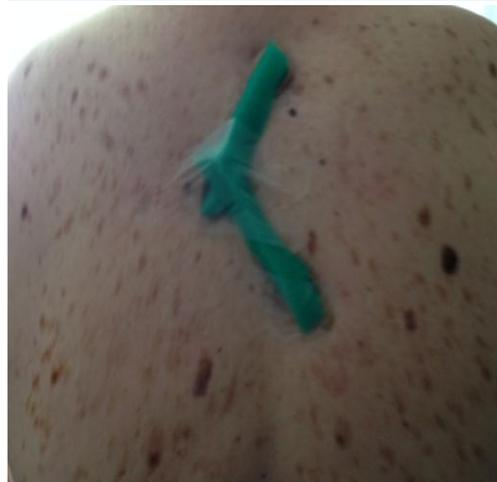

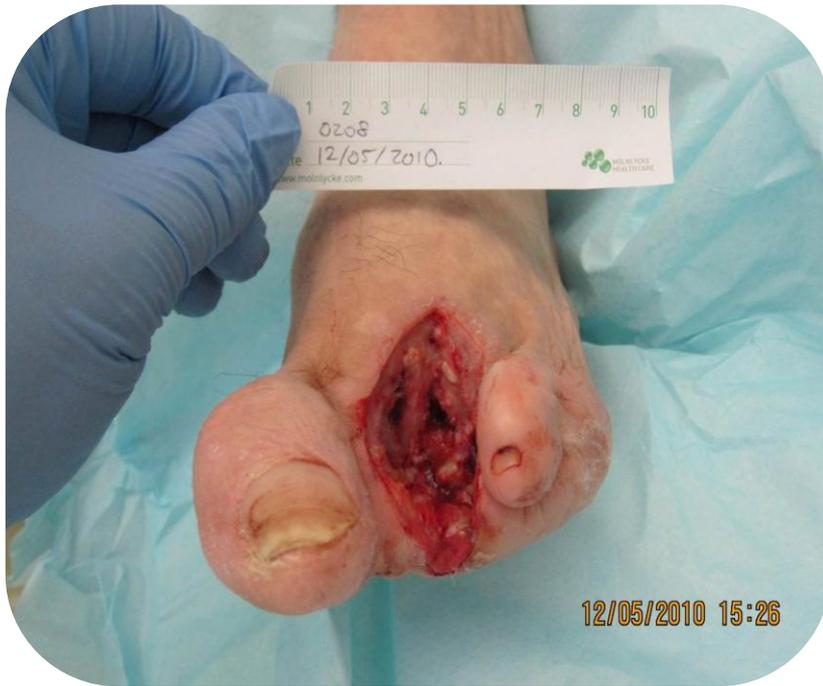

2 Toe Amp



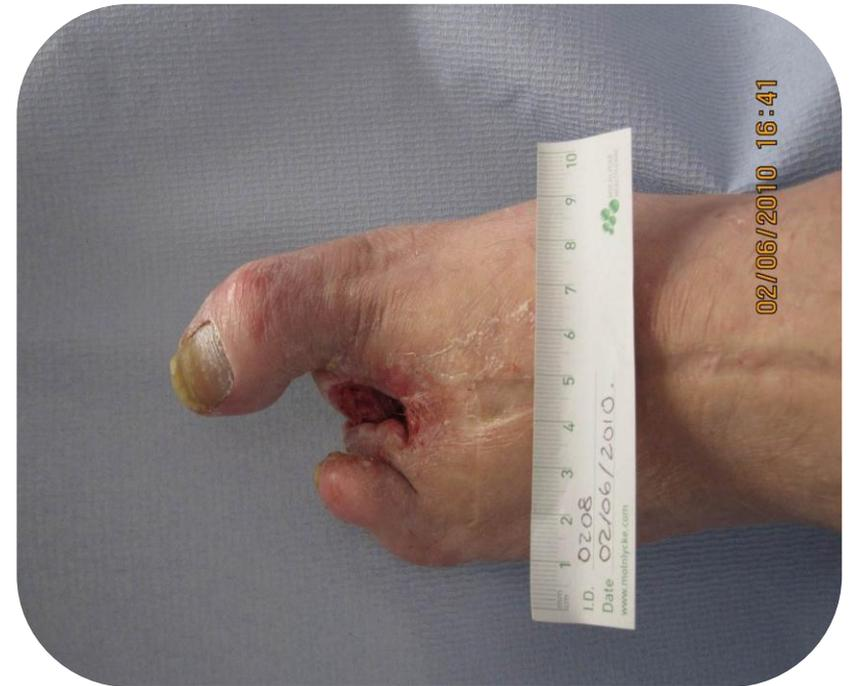

2 months post op



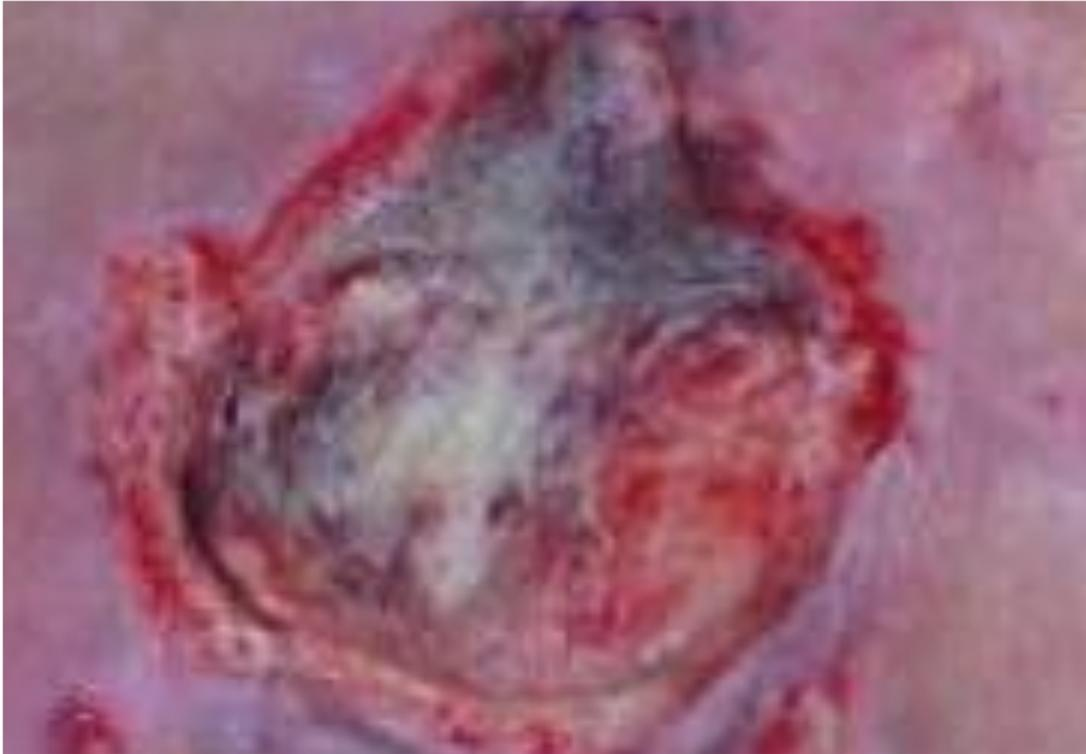

Pressure Ulcer





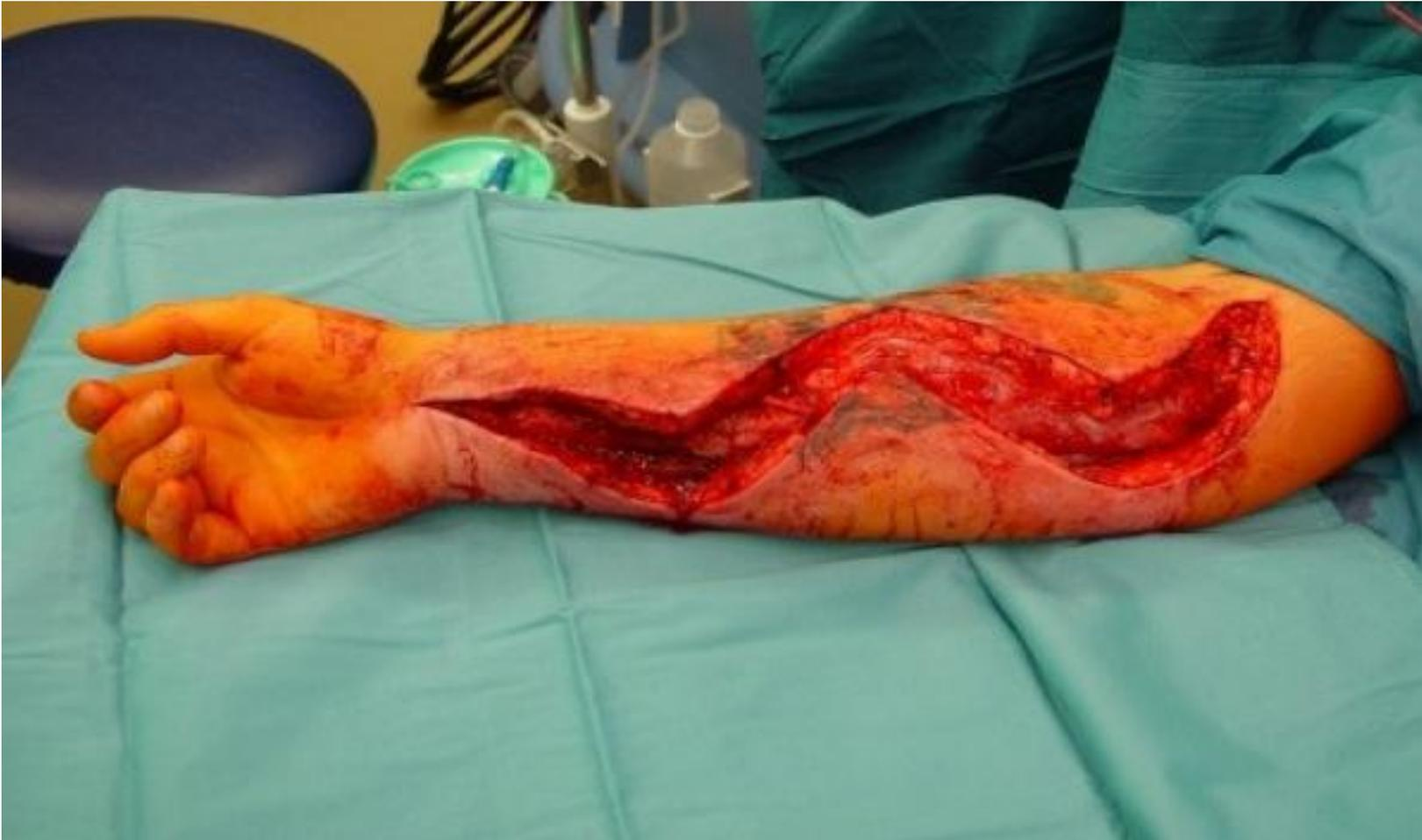

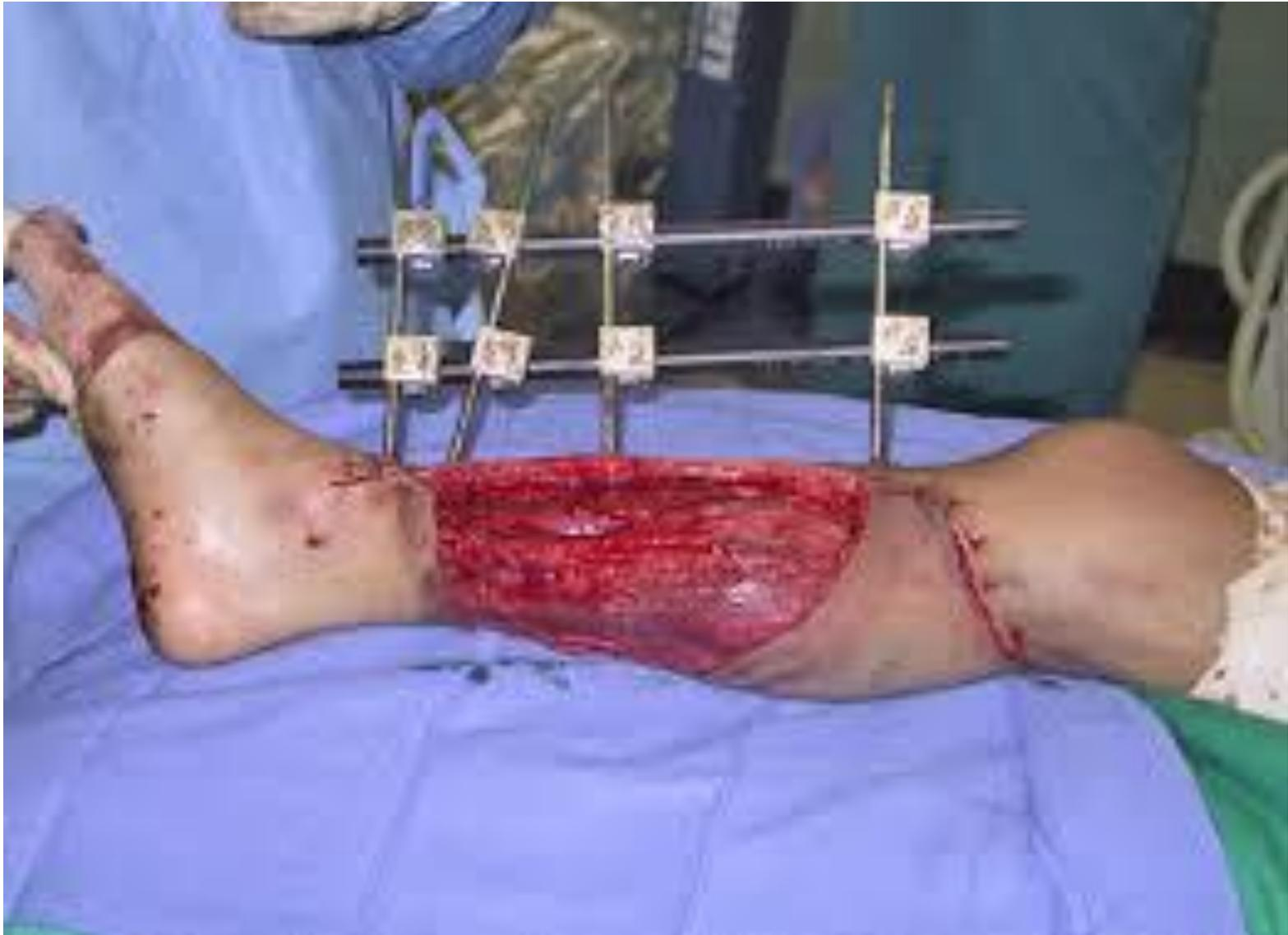

1

